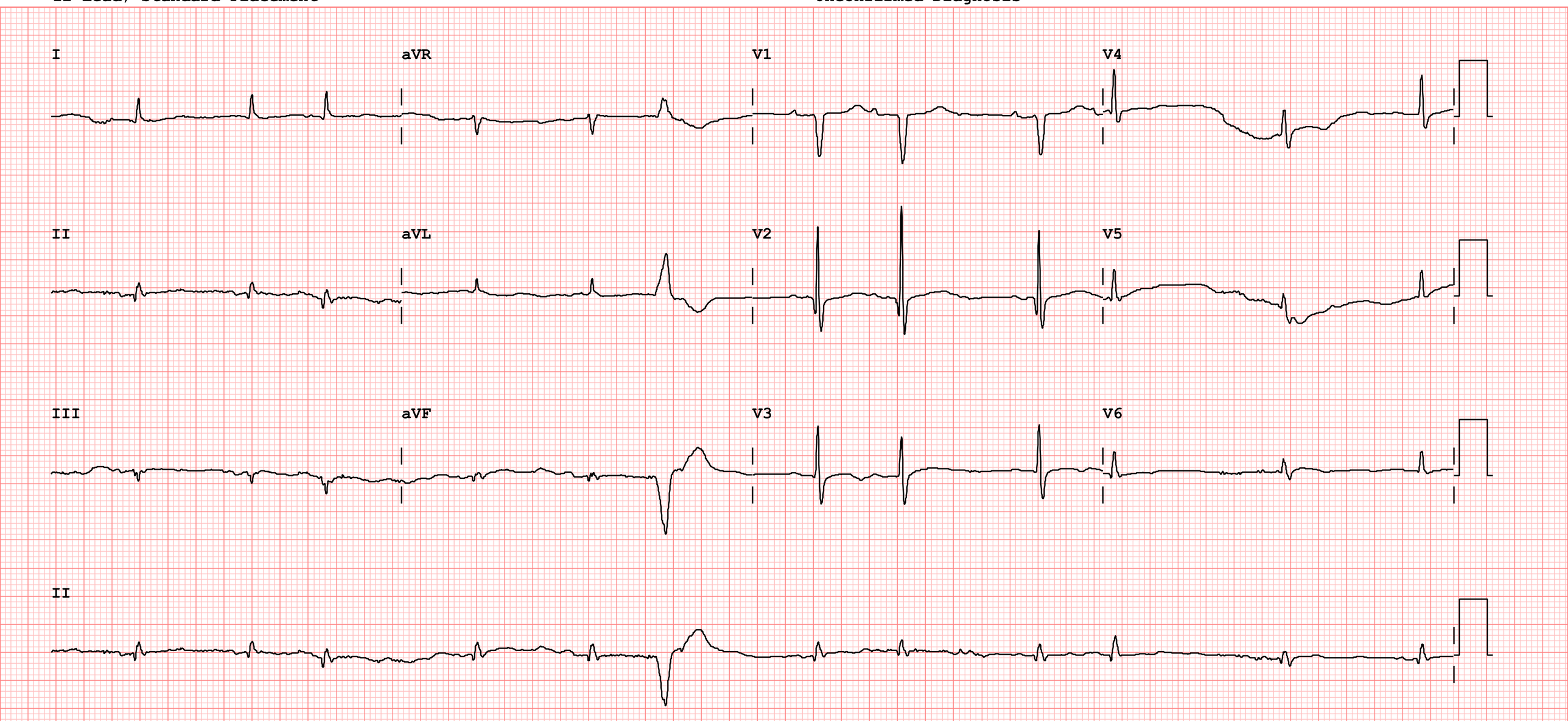
PINGILI DHARMAREDDY 02/07/2024 11:09:47

88 Years Male SRINIVASA HEART CENTRE,HNK,WGL.

Rate	61	. SINUS OR ECTOPIC ATRIAL RHYTHM.....P axis (-45,135)
RR	984	. MULTIPLE PREMATURE COMPLEXES, VENT & SUPRAVEN.....V and SV complexes w/ short R-R
PR	170	. LOW VOLTAGE, EXTREMITY LEADS.....all extremity leads <0.5mV
QRSD	97	. PROBABLE ANTEROSEPTAL INFARCT, OLD.....Q >30mS & abn ST-T, V1-V2
QT	475	. BASELINE WANDER IN LEAD(S) V5
QTcB	479	
QTcF	478	
--AXIS--		
P	-54	
QRS	-7	
T		

- ABNORMAL ECG -

12 Lead; Standard Placement Unconfirmed Diagnosis



Device: Speed: 25 mm/sec Limb: 10 mm/mV Chest: 10.0 mm/mV F 60~ 0.15-150 Hz 100B CL P?